ISSN: 2457-0443



INTERNATIONAL JOURNAL OF AYUSH CASE REPORTS (IJA CARE)

Palmar Psoriasis' Successfully Treated with Homoeopathy – A Case Study

Venkatesan H

MD(Hom), PG Diploma in Biostatistics

Associate Professor, Vinayaka Mission's Homoeopathic Medical College and Hospital, A Constituent College of Vinayaka Mission's Research Foundation – Deemed to be University, Salem, Tamil Nadu - 636308. India

Abstract:

Palmoplantar psoriasis is a variant of psoriasis that characteristically affects the skin of the palms and soles. It features hyperkeratotic, pustular, or mixed morphologies. It is chronic in nature and produces significant disfigurement and / or functional disability. As such, they are associated with substantial impairment in quality of life. This is such a case report of a patient with Palmar Psoriasis successfully managed by Homoeopathic treatment. A male patient of 49 years with the complaints of Chronic Palmar psoriasis was treated with the Homoeopathic Medicines Petroleum and Cardiospermum Halicacabum for about 6 months without any recurrence and good quality of life.

Key Words: Cardiospermum Halicacabum, Homoeopathy, Palmar Psoriasis, Palmoplantar psoriasis, Petroleum.

Received: 29.10.2019 Revised: 04.12.2019 Accepted: 12.12.2019



*CORRESPONDING AUTHOR:

Dr. Venkatesan H

MD (Hom), PG Diploma in Biostatistics., Associate Professor, Vinayaka Mission's Homoeopathic Medical College and Hospital, A Constituent College of Vinayaka Mission's Research Foundation – Deemed to be University, Salem, Tamil Nadu - 636308

Email:venkathompath@gmail.com

Mobile: +919865134561

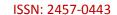



Introduction:

Psoriasis is a common relapsing chronic inflammatory dermatosis that affects about 1.53% of the general population and produces significant morbidity. Palmoplantar psoriasis is its localized form that can exist alone in the absence of other typical psoriatic lesions or may accompany psoriatic lesions elsewhere. Palmoplantar psoriasis is a variant of psoriasis that characteristically affects the skin of the palms and soles. It features hyperkeratotic, pustular, or mixed morphologies. [2]

A close clinical differential diagnosis of palmo-plantar psoriasis is hyperkeratotic palmo-plantar dermatitis. In situations when palmo-plantar sites are solely involved, diagnosis becomes particularly challenging. Both palmo-plantar psoriasis and dermatitis are recurrent diseases which interfere with daily activities. The presence of sharply demarcated and symmetrically distributed erythematous plaques, silvery nature of scales, involvement of the thenar and hypothenar eminences and knuckles of hands and insteps of feet, with associated regular and coarse nail pits in the absence of nail-fold lesions, can be taken as features in favor of psoriasis, while ill-defined, usually asymmetrically distributed plaques, with

history of prior exudation, suggest dermatitis.^[3]

The exact cause palmoplantar pustulosis is unknown. However, palmoplantar psoriasis is caused by a combination of genetic and environmental factors. The most common genetic factor associated with palmoplantar psoriasis includes the human leukocyte antigen (HLA) Cw6.^[4]

Patients with palmoplantar psoriasis report symptoms that may include itching, pain, and fissuring. Though spontaneous remission can occur, the persistence of flares common. Patients may experience exacerbations brought on by seasonal changes, household work, and detergents. In fact, palmoplantar psoriasis is more common amongst farmers, manual laborers, and housewives. Significant palmoplantar skin disease may indicate underlying joint disease.

On physical exam, thick hyperkeratotic plaques, sterile pustules, or a mixture of morphologies may be seen in palmoplantar psoriasis. Hyperkeratotic plaques are the most common subtype. Symmetrically distributed lesions are common, as well as erythema, fissuring, and scaling. Sites other than the hands and feet are commonly



involved, with 33% of patients having up to 10% of their body surface area involved in studies. The most common locations include the thenar, hypothenar, and central portion of the palms and soles^[5-6]

Psoriasis palmoplantar (PPP) is a disease with high impact on patients' quality of life. There are several conventional therapies that try to treat it but, many times, it means a challenge to the dermatologist. In the last decade, development of biological treatments have improved the course of the disease.^[7] In India, overall incidence of Psoriasis among total patients attending skin OPD is 0.28 to 0.44%. Modern medical science treats psoriasis with Psoralen and Ultraviolet therapy (PUVA). But the disease has high recurrence rate. [8]

Case History:

A male patient of 49 years with the complaints of itching eruptions on the

palmar aspects of both of his hands came for consultation on 19.02.2015. He was also having ulcers in the eruption areas. On examination it is found that the eruptions are more in the left hand and also there found a deep ulcer which tends to bleed easily. On Local examination the condition was diagnosed as Bilateral Plamar Psoriasis and its sub variant is Plaque Psoriasis since finer scales can be scrapped from the eruption site which left behind small Hemorrhagic Spots [9] as shown in Figure-1.The patient was apparently normal except the presenting skin complaints. His generals were clinically normal. The symptoms considered for the selection of medicine were Bilateral Eruptions on palms, Itching Eruptions on Palms, Bleeding Ulcers on Palms, Cracked Skin & Bleeds after scratching. The Repertorial Result is shown in Chart No.1.

ISSN: 2457-0443

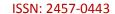



Treatment Given

The Patient was treated with the Indicated Remedy Petroleum in 30C & 200C Potencies internally. The medicine was selected on the basis of the following

symptoms: Rough & Cracked skin; Red Raw Cracks Bleeds easily; Psoriasis of Hands; dirty, hard & rough looking; severe itching till it bleeds.^[10] Cardiospermum Halicacabum Mother Tincture was prescribed for external application.^[11]

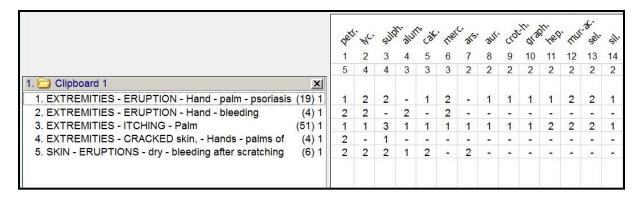

Chart No. 1 - Repertorial Analysis

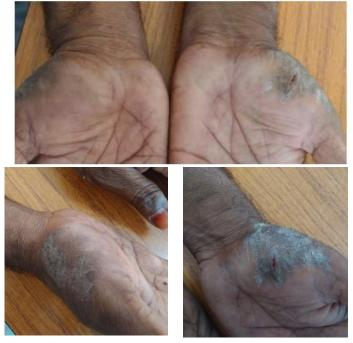

Figure-1: Clinical Images of the Eruptions Taken on 19.02.2015

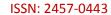



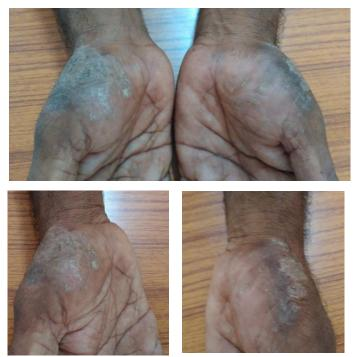

Figure-2: Clinical Images of the Eruptions Taken on 11.03.2015

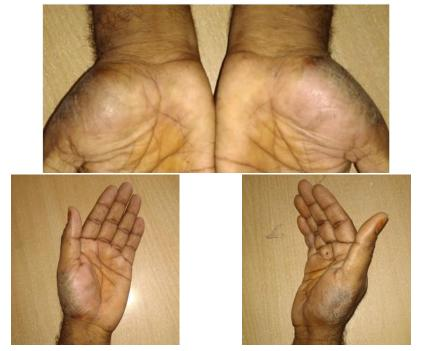

Figure-3: Clinical Iamges of the Eruptions Taken on 17.06.2015

www.ijacare.in



INTERNATIONAL JOURNAL OF AYUSH CASE REPORTS (IJA CARE)

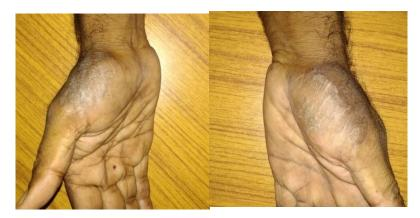

Figure-4: Clinical Iamges of the Eruptions Taken on 10.09.2015

Result and Discussion

Drastic improvement was noticed in the first month of treatment itself. As Shown in Figure.2 (Picture Taken on 11.03.2015) the Deep Ulcer over the Left Hand Thenar area started healing along with reduction in Scaling and Thickening of the adjacent areas of Eruptions. In the 4th Month Visit,the Ulcer got completely healed and the pink coloured new normal skin layer stared developing over the eruption area as Shown in Figure.3 (Picture Taken on 17.06.2015). The Psoraiatic eruptions over the patients hands were completely healed with normal skin layer as shown in Figure.4 (Picture Taken on 10.09.2015). The patient was totally treated for Six Months. At the end of the treatment all the eruptions presented over his palms were healed and new skin formation was also noted.^[12]

Conclusion:

The Palmar Psoriasis disappeared completely with Homoeopathic treatment in Six months of time. Further the patient was

monitored for the next one year with no recurrence. This case stands as an example that Homoeopathy can be more efficacious in treating chronic pathological diseases like Palmoplantar Psoriasis. Further study on more number of patients is needed for concrete conclusion.^[13]

References:

- 1. Rao A, Khandpur S, Kalaivani M. A study of the histopathology of palmoplantar psoriasis and hyperkeratotic palmo-plantar dermatitis. Indian J Dermatol Venereol Leprol [serial online]. 2018; 84:27-33.
- 2. Miceli A, Schmieder GJ. Palmoplantar Psoriasis. [Updated 2019 Jun 3]. In: Stat Pearls [Internet]. Treasure Island (FL): StatPearls Publishing; 2019 Jan.
- 3. Berth Jones J. Eczema, Lichenification, Prurigo and Erythroderma. In: Burns T, Breathnach S, Cox N, Griffiths C, editors. Rook's Textbook of



- Dermatology. Sussex: Wiley-Blackwell; 2010. p. 23.20.
- 4. Asumalahti K, Ameen M, Suomela S, et al. Genetic analysis of PSORS1 distinguishes guttate psoriasis & palmoplantar pustulosis. J. Invest. Dermatol. 2003;120(4):627-32.
- 5. Chopra A, Maninder. Gill SS. Hyperkeratosis of palms and soles: clinical study. Indian J Dermatol Venereol Leprol. 1997;63(2):85-8.
- 6. Kumar B, Saraswat A, Kaur I. Palmoplantar lesions in psoriasis: a study of 3065 patients. Acta Derm. Venereol. 2002;82(3):192-5.
- 7. Irene Latour Álvarez, Estela García Peris, et al. Hyperkeratotic palmar psoriasis. Patient difficult to treat with an excellent response to etanercept therapy. Journal of the American Academy of Dermatology, 2016.;4(5): 252.
- 8. Aradhya, V., Paltye, P., & Ranjan, M. Ayurvedic Management of Kitibha Kushta (Psoriasis) A Case Study. International Journal of AYUSH Case Reports, 2019;3(3): 212-217.
- 9. Kim, W. B., Jerome, D., & Yeung, J. Diagnosis and management of psoriasis. Canadian family physician Medecin de famille canadien, 2017;63(4), 278–285.

- William Boericke, Pocket Manual of Homoeopathic Materia Medica and Repertory, Reprint 2016, B.Jain Publishers Pvt. Ltd: 500-502
- 11. David S. Riley, Materia Medica of New and Old Homoeopathic Medicines, Springer-Verlag GmbH, 2012.
- 12. Jong M, Homeopathic and conventional therapies for chronic skin diseases A prospective study on effectiveness and safety, European Journal of Integrative Medicine. 2009; 1 (4): 192-193.
- 13. Venkatesan H. Homoeopathic Treatment protocol in the management of Chronic Recurrent Pancreatitis with Pseudo Cyst-A Rare Case Report. Int. J AYUSH CaRe. 2018; 2(3): 18-26.

Guarantor: Corresponding author is guarantor of this article and its contents.

Conflict of interest: Author declares that there is no conflict of interest.

Source of support: None

How to cite this article:

Venkatesan H, 'Palmar Psoriasis' Successfully Treated with Homoeopathy- A Case Study. Int. J. AYUSH CaRe. 2019; 3(4):260-266.